Virtual VSIG JC: An Interesting Case

3.25.21

Erin K. Greenleaf, MD MSc Washington University in St. Louis Department of Surgery Section of Vascular Surgery



NATIONAL LEADERS IN MEDICINE

Patient JC

60yo M presenting with progressively enlarging lower abdominal mass associated with a partial bowel obstruction, outflow obstruction of his transplant kidney, and bilateral lower extremity swelling.

Preoperative Imaging

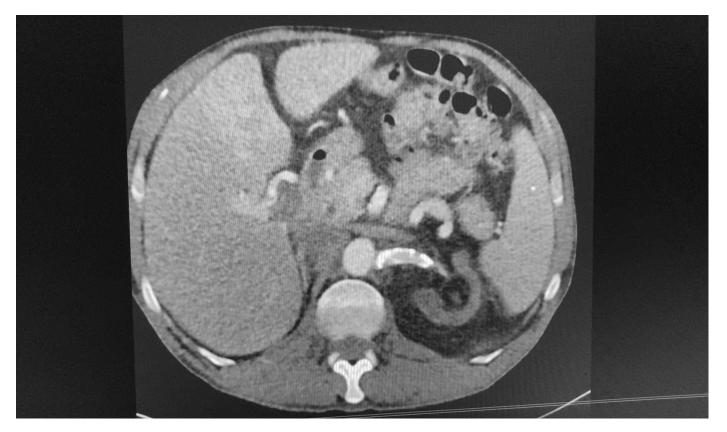

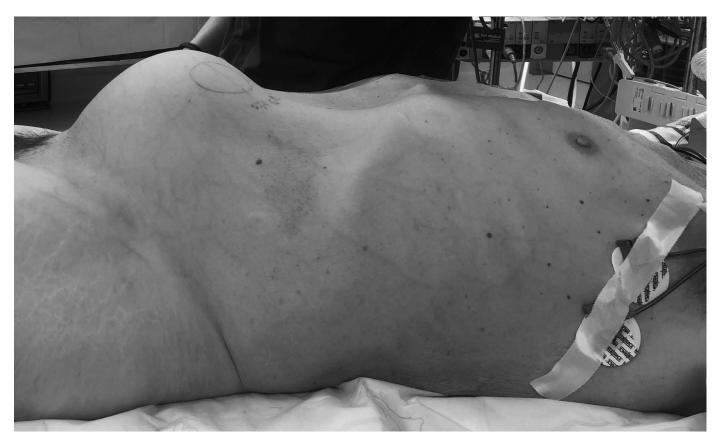

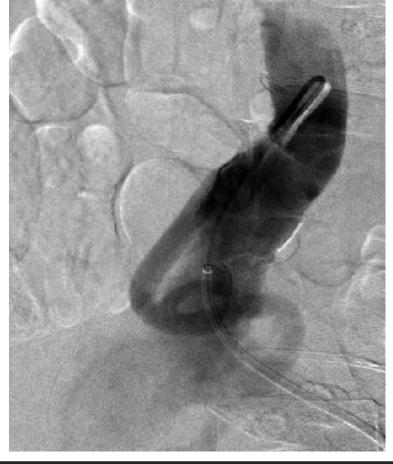

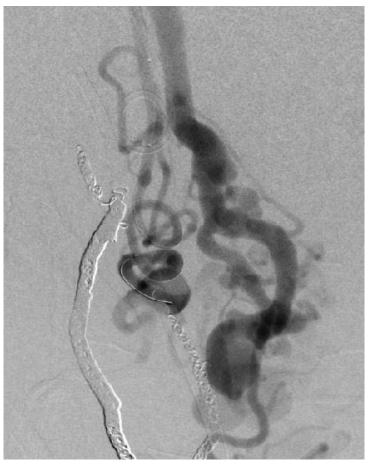

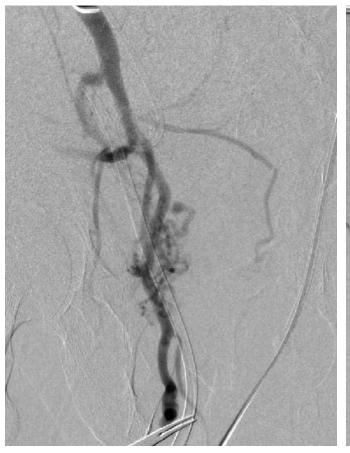

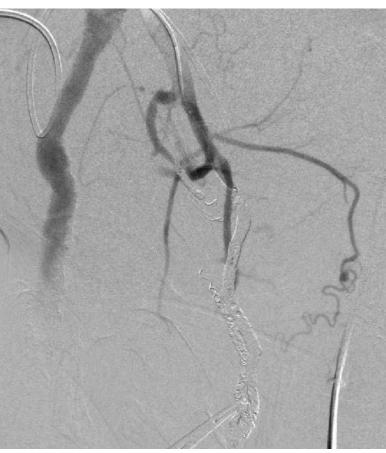

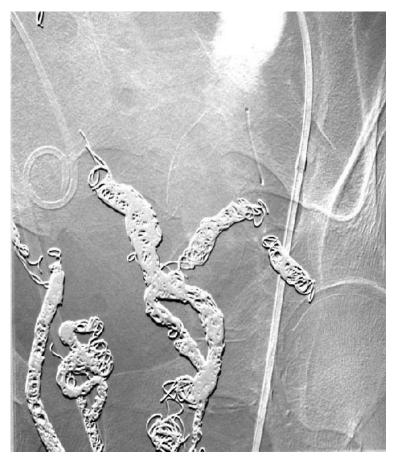

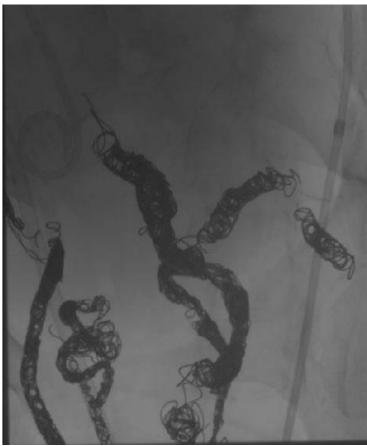



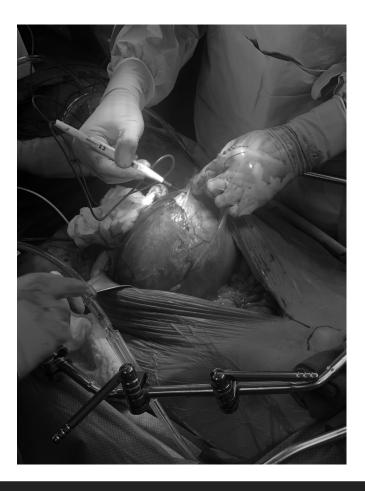

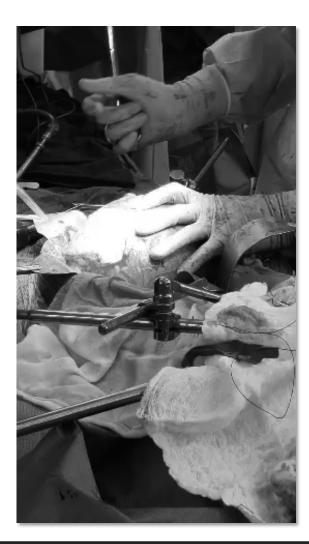

Postoperative Course & Follow-up

- Recovered without complication and discharged to home one week later
- Outpatient visit one month later, recovering well and with resolution of preoperative symptoms

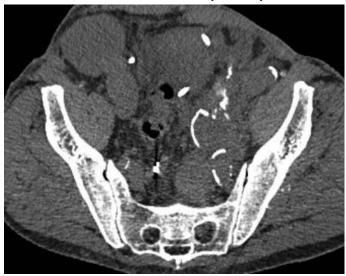

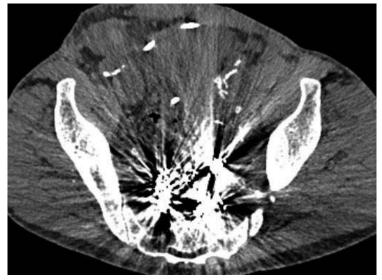

Postoperative Course & Follow-up

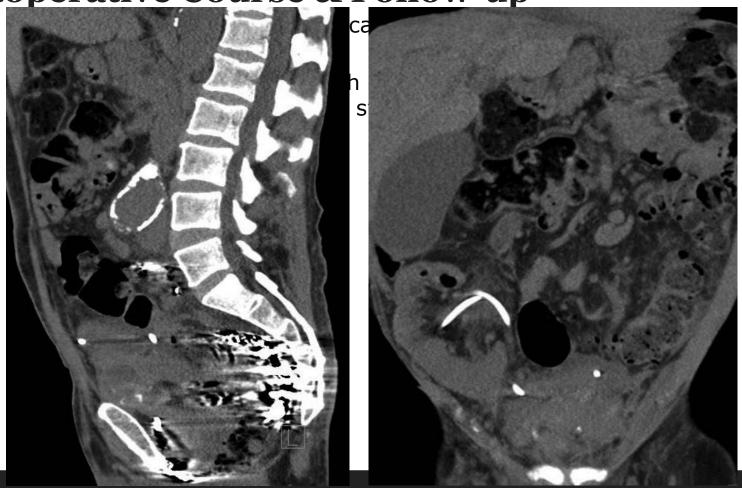

Washington University School of Medicine • Barnes-Jewish Hospital

Department of Surgery

Virtual VSIG JC: An Interesting Case

Erin K. Greenleaf, MD MSc ekgreenleaf@wustl.edu



NATIONAL LEADERS IN MEDICINE